





Case Report

International Journal of Molecular and Immuno Oncology



Case report – Muir–Torre syndrome – A skin-deep manifestation of underlying malignancy

Nazneen Pallikkalakathu¹, Mopuri Chaitanya Kumar Reddy², Afshan Pallikkalakathu³

Departments of ¹Medical Oncology and ²Surgical Oncology, Smita Memorial Hospital and Research Centre, Thodupuzha, ³Department of Oral Pathology and Microbiology, Indira Gandhi Institute of Dental Science, Ernakulam, Kerala, India.



*Corresponding author: Nazneen Pallikkalakathu, Consultant Medical Oncologist, Department of Medical Oncology, Smita Memorial Hospital and Research Centre, Thodupuzha, Kerala, India.

nazneen.noorah@gmail.com

Received: 16 October 2024 Accepted: 21 November 2024 Published: 27 December 2024

DOI 10.25259/IJMIO_26_2024

Quick Response Code:



ABSTRACT

We report a case of Muir–Torre syndrome in an Indian male patient diagnosed with synchronous malignancy of squamous cell carcinoma and adenocarcinoma colon, with a strong family history of gastrointestinal malignancies. Next-generation sequencing revealed germline mutations in Mut S homolog 6. Skin tumors particularly sebaceous carcinoma, sebaceous adenoma, squamous cell carcinoma, and keratoacanthoma serve as cutaneous markers for internal malignancy.

Keywords: Synchronous, Muir-Torre syndrome, Cutaneous markers, Next-generation sequencing, Mutation

INTRODUCTION

Muir–Torre syndrome (MTS) is a rare autosomal dominant genodermatoses that presents with skin manifestations such as sebaceous neoplasms and visceral malignancies. The recognition of their skin findings is important not only for the initiation of appropriate therapy but also for the detection of other associated abnormalities, including malignancy in these frequently multisystem disorders.

CASE REPORT

We present a case report of a 55-year-old male with a history of non-healing ulcer over the left nasolabial fold [Figure 1]. He underwent wide local excision of the lesion and it was suggestive of well-differentiated squamous cell carcinoma keratoacanthoma type.

After 5 months, he was again evaluated for right hypochondriac pain. Contrast-enhanced computed tomography abdomen showed a lesion in the colon. A colonoscopy showed an ulcerative lesion in the hepatic flexure. He underwent a biopsy of the lesion, and it was suggestive of adenocarcinoma. His carcinoembryonic antigen was elevated with a value of 6.47 ng/mL. He underwent a right hemicolectomy, and a histopathological examination revealed the colon tumor as a well-differentiated adenocarcinoma with the classification of pT3N0 (American Joint Committee on Cancer; AJCC 8th Edition). Immunohistochemistry showed strong staining of MLH1 [Figure 2] and loss of Mut S homolog (MSH)2 [Figure 3] and MSH6. He gives a family history of gastrointestinal malignancies in his paternal side nephews. He underwent next-

This is an open-access article distributed under the terms of the Creative Commons Attribution-Non Commercial-Share Alike 4.0 License, which allows others to remix, transform, and build upon the work non-commercially, as long as the author is credited and the new creations are licensed under the identical terms. ©2024 Published by Scientific Scholar on behalf of International Journal of Molecular and Immuno Oncology

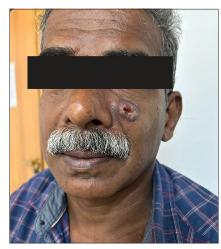

Figure 1: Non-healing ulcer over the left nasolabial fold.

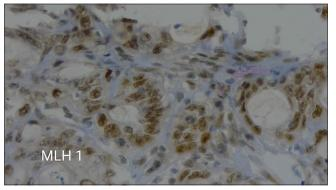

Figure 2: A microscopic view at 40× magnification showing immunohistochemical staining for MLH1.

generation sequencing, which showed a pathogenic variant in the MSH 6 gene (p. Gly1157Ser).

The patient was referred to a geneticist for genetic counseling. He was made aware of his elevated risk of acquiring tumors, his family's history of gastrointestinal cancers, and the significance of routine monitoring and follow-up.

DISCUSSION

MTS is a variant of Lynch syndrome that was first described in 1967 by Dr. Muir and in 1968 by Dr. Torre.^[1] It is a rare autosomal dominant disorder characterized by the presence of sebaceous gland neoplasms and visceral malignancies such as gastrointestinal and genitourinary malignancies. The presence of theses tumors should serve as an indication to initiate screening [Table 1].

The most commonly seen sebaceous tumors in MTS are sebaceous adenomas and keratoacanthomas. The common site for skin lesions is the trunk, but can also be seen on the face. These cutaneous manifestations precede the appearance of internal malignancies. Of the skin lesions associated with

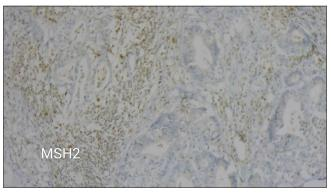

Figure 3: A microscopic view at 10× magnification showing weak immunohistochemical staining for MSH2.

 Table 1: Screening recommendations.

Physical examinations	Yearly including breast in women, testicular and prostate in men
Laboratory Tests	Full blood count, CA125, CEA, fecal
,	occult blood, and urine analysis
Colonoscopy	Every 1–2 years, from age 25 years
	or 5 years before the youngest age of
	diagnosis of colorectal cancer in the
	family, and annually from age 40 years
Pelvic examination	Annually in women with transvaginal
	ultrasonography and endometrial
	biopsy in patients with a gene mutation
	from age 25 years
Consider gastroscopy	Every 1–2 years in the family with a
с II	history of gastric cancer
Consider renal	Every 1–2 years in families with a
ultrasonography	history of renal tract cancer
Consider prophylactic	In patients with gene mutation
colectomy	
CEA: Carcinoembryonic antigen, CA125: Cancer antigen125	

MTS, 22% of skin tumors occur as the initial lesion, 6% occur synchronously, and 56% arise after diagnosis of visceral malignancy.^[2] Colorectal cancer is the most frequently associated visceral cancer in MTS. Other associated cancers include lung, endometrial, ovarian, parotid, breast, gastric, small intestinal, and hematological. The median age for onset of malignancies is 53 years.^[3] MTS is caused by germline variants in the DNA mismatch repair genes and is considered a phenotypic variant of Lynch syndrome. Onethird of cases of MTS are caused by mutY DNA glycosylase (MUTYH) variants and may represent a clinical phenotype of MUTYH-associated polyposis, an autosomal recessive polyposis syndrome caused by biallelic pathogenic variants in the base excision repair gene MUTYH.^[4] In one study, MutL protein homolog1 (MLH-1) mutations displayed a positive predictive value (PPD) of 88%, whereas MSH-2 and MSH-6 displayed values of 55% and 67%, respectively, whereas the combinations of MLH-1 with MSH-6 showed 100% PPD.^[5] These mutations can arise sporadically, and thus history of a corresponding visceral cancer must also be present to make the diagnosis.^[6] Recently, there have been some reports of MTS patients developing central nervous system (CNS) tumors. The majority of these cases appear to have occurred years after colorectal carcinoma. Interestingly, MSH-2 was positive in all patients with CNS tumors with the maintenance of normal MLH-1 and had strong family histories of CNS malignancy.^[7,8]

Adenocarcinoma of the colon in the setting of MTS tends to be multifocal and occurs almost a decade earlier than in sporadic cases. In addition, the proximal colon is more often affected, compared with unifocal involvement of the distal colon in sporadic cases.

Although there is a lot of published research on MTS, our case study aims to highlight the critical impact of genetics on cancer. This will help pave the way for future genetic mapping of oncological malignancies and increase understanding of the illness. Finding a diagnosis in one patient can save numerous others in this specific situation alone. Genetic testing can help us identify common mutations in these populations and may aid in the development of new targeted treatments. Molecular diagnosis has an important role in detecting patients who are carriers of mutations of the mismatch repair system since such individuals present an 80–100% risk of developing cancer.^[9,10] These mutations should never be overlooked in the modern era, thanks to sophisticated technologies such as next-generation sequencing, which emphasizes the significance of taking detailed history and clinical examination of the patient.

CONCLUSION

The presence of skin sebaceous tumors associated with a personal or family history of gastrointestinal malignancies is very suggestive of MTS, and the biopsy specimen should be immunohistochemically stained to identify the mutated gene, followed by germline testing of the corresponding gene. While similar DNA mismatch repair gene mutations link MTS to Lynch syndrome, MTS can also entail a variety of non-colorectal and non-genitourinary malignancies as well as unique skin manifestations. A comprehensive evaluation of both cutaneous and internal findings is crucial to ensure accurate diagnosis management and prevent the oversight of other malignancies or genetic abnormalities.

The tumors in MTS must be treated by standard methods according to the site of the cancer. Genetic counseling for risk identification and close follow-up for cancer screening is especially important in these scenarios.

Ethical approval

Institutional Review Board approval is not required.

Declaration of patient consent

The authors certify that they have obtained all appropriate patient consent.

Financial support and sponsorship

Nil.

Conflicts of interest

There are no conflicts of interest.

Use of artificial intelligence (AI)-assisted technology for manuscript preparation

The authors confirm that there was no use of artificial intelligence (AI)-assisted technology for assisting in the writing or editing of the manuscript, and no images were manipulated using AI.

REFERENCES

- 1. Muir EG, Bell AJ, Barlow KA. Multiple primary carcinomata of the colon, duodenum, and larynx associated with keratoacanthomata of the face. Br J Surg 1967;54:191-5.
- 2. Akhtar S, Oza KK, Khan SA, Wright J. Muir-Torre syndrome: Case report of a patient with concurrent jejunal and ureteral cancer and a review of the literature. J Am Acad Dermatol 1999;41:681-6.
- 3. Jones B, Oh C, Mangold E, Egan CA. Muir-Torre syndrome: Diagnostic and screening guidelines. Aust J Dermatol 2006;47:266-9.
- 4. Gay JT, Troxell T, Gross GP. Muir-Torre syndrome In: Stat Pearls. Treasure Island, FL: Stat Pearls Publishing; 2020.
- 5. Chhibber V, Dresser K, Mahalingam M. MSH-6: Extending the reliability of immunohistochemistry as a screening tool in Muir-Torre syndrome. Mod Pathol 2008;21:159-64.
- Ponti G, Pellacani G, Seidenari S, Pollio A, Muscatello U, Tomasi A. Cancer-associated genodermatosis: Skin neoplasms as clues to hereditary tumor syndromes. Crit Rev Oncol Hematol 2013;85:239-56.
- Lehrer MD, Lynch H, Glembocki DJ, Patel NB. Glioblastoma multiforme as initial internal malignancy in Muir-Torre syndrome (MTS). JAAD Case Rep 2015;1:381-3.
- 8. Kurtzman DJ, Fabiano AJ, Qiu J, Zeitouni NC. Muir-Torre syndrome and central nervous system malignancy: Highlighting an uncommon association. Dermatol Surg 2015;41:856-9.
- 9. Ponti G, Ponz de Leon M. Muir-Torre syndrome. Lancet Oncol 2005;6:980-7.
- 10. Lynch HT, de la Chapelle A. Hereditary colorectal cancer. N Engl J Med 2003;348:919-32.

How to cite this article: Pallikkalakathu N, Reddy MC, Pallikkalakathu A. Case report – Muir–Torre syndrome – A skin-deep manifestation of underlying malignancy. Int J Mol Immuno Oncol. 2024;9:116-8. doi: 10.25259/ IJMIO_26_2024